

GRADE: 9 TERM: 1 LIFE AND LIVING

RESOURCE 1

J. Store/Shutterstock

LABELLED DIAGRAM OF AN ANIMAL CELL

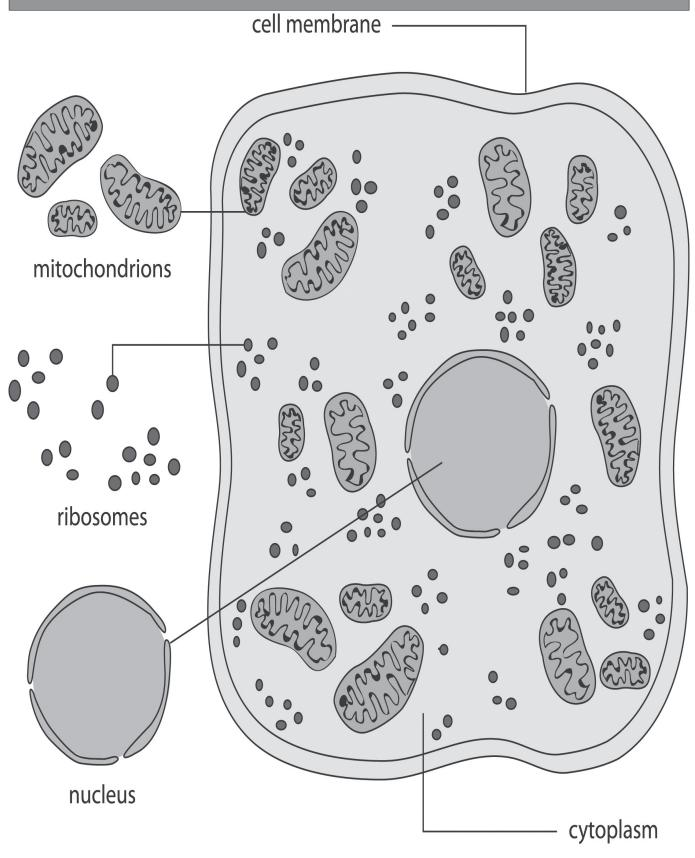

LABELLED PHOTOGRAPH OF A LIGHT MICRSCOPE

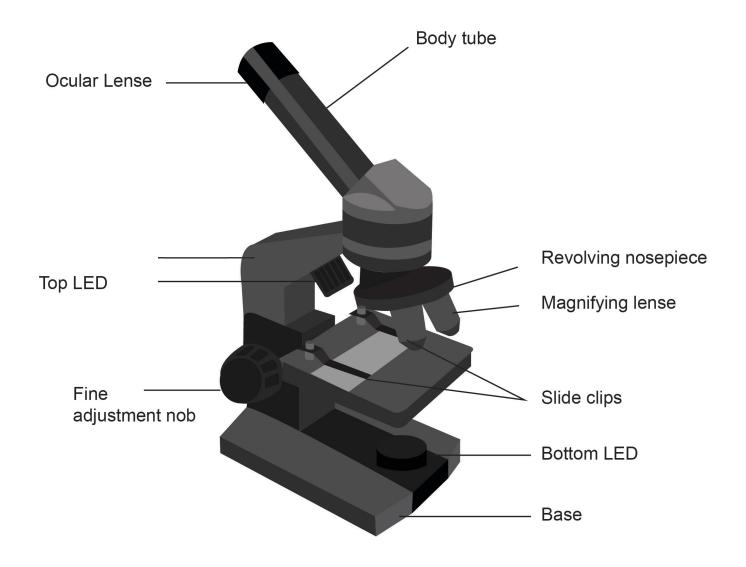

Photoiconix/Shutterstock

LABELLED DIAGRAM OF A PLANT CELL

Plant Palisade Cell

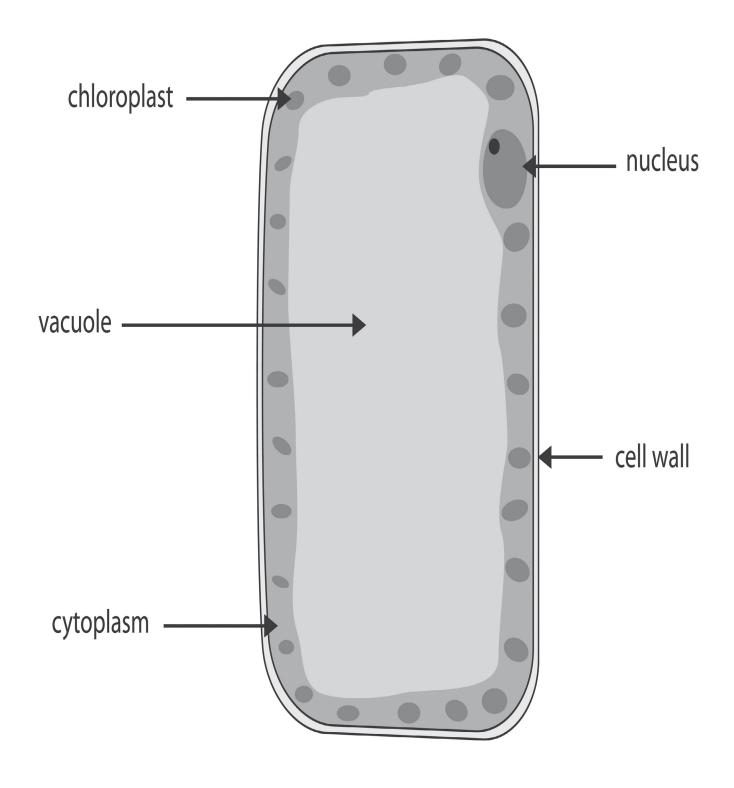

RESOURCE 4.1

P. Xunbin/Shutterstock

MICROGRAPH OF PLANT CELLS

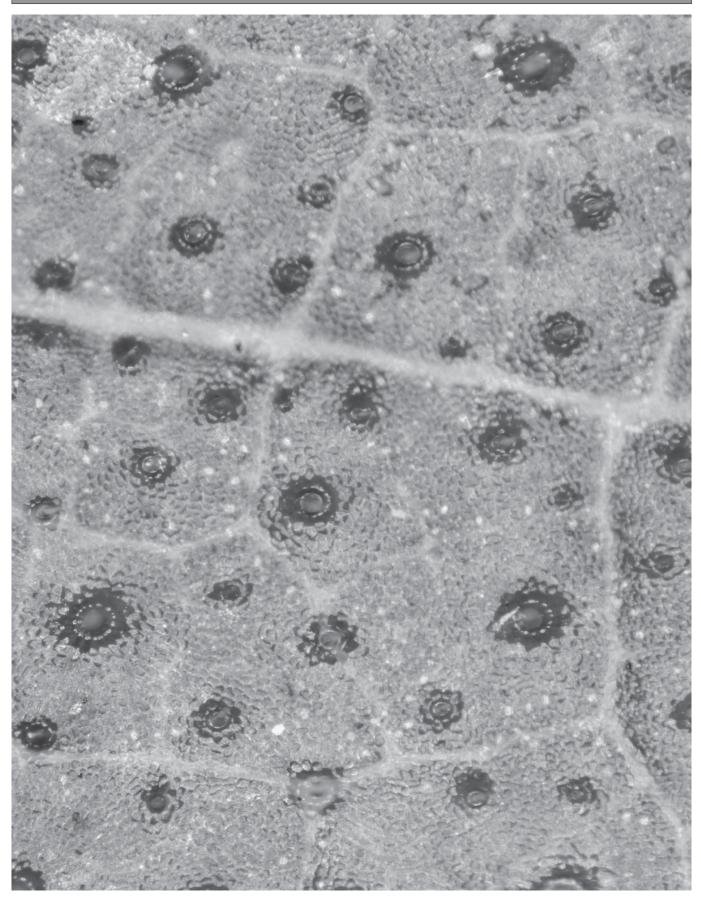

RESOURCE 4.2

Dimarion/Shutterstock

MICROGRAPH OF ANIMAL CELLS

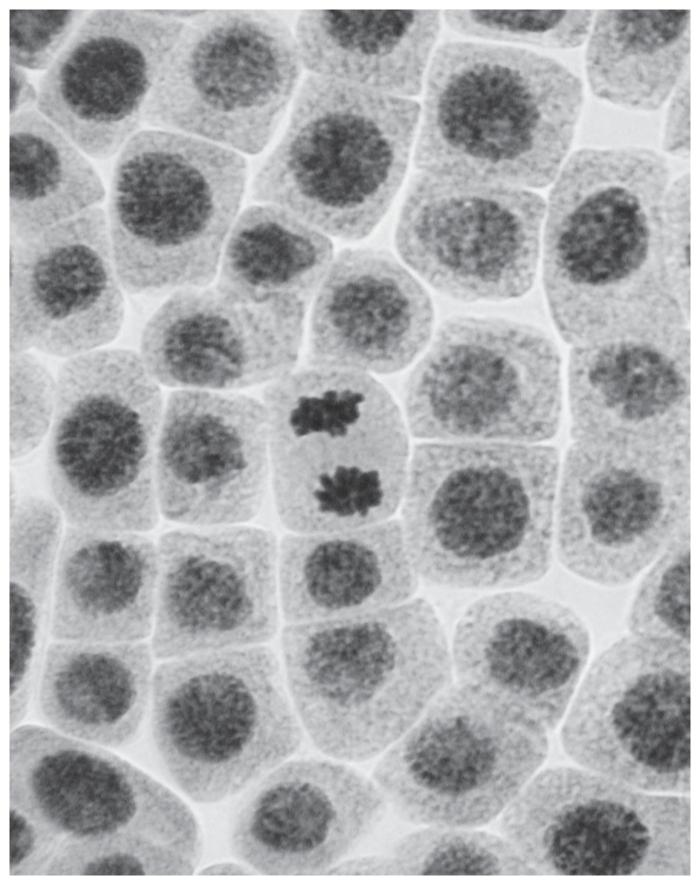

T. Tumwapee/Shutterstock

MICROGRAPH OF CHEEK CELLS MUSCLE CELLS

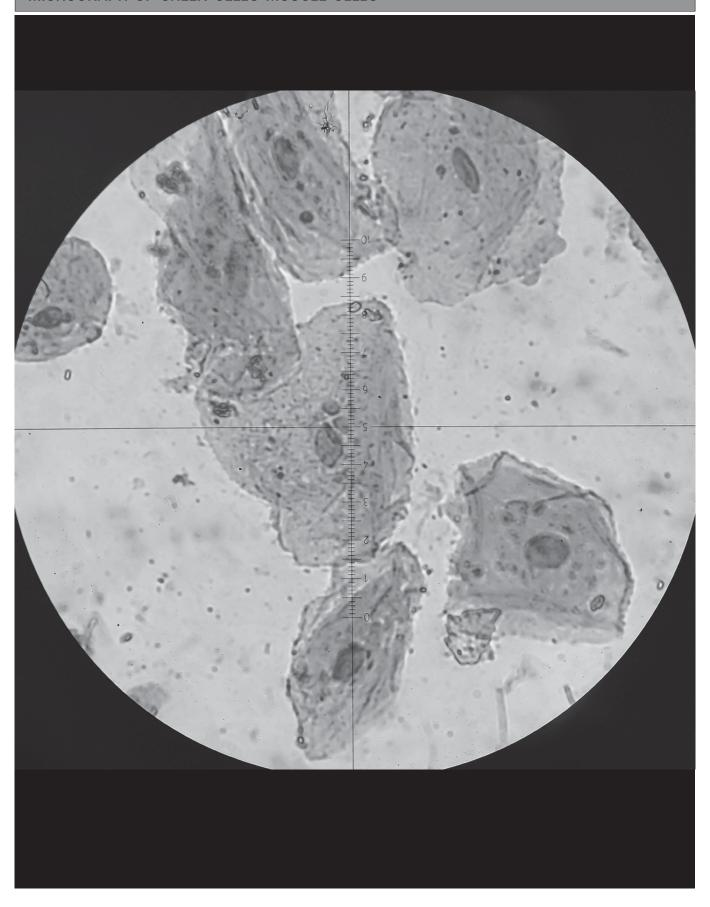

J.Calvo/Shutterstock

MICROGRAPH OF MUSCLE CELLS

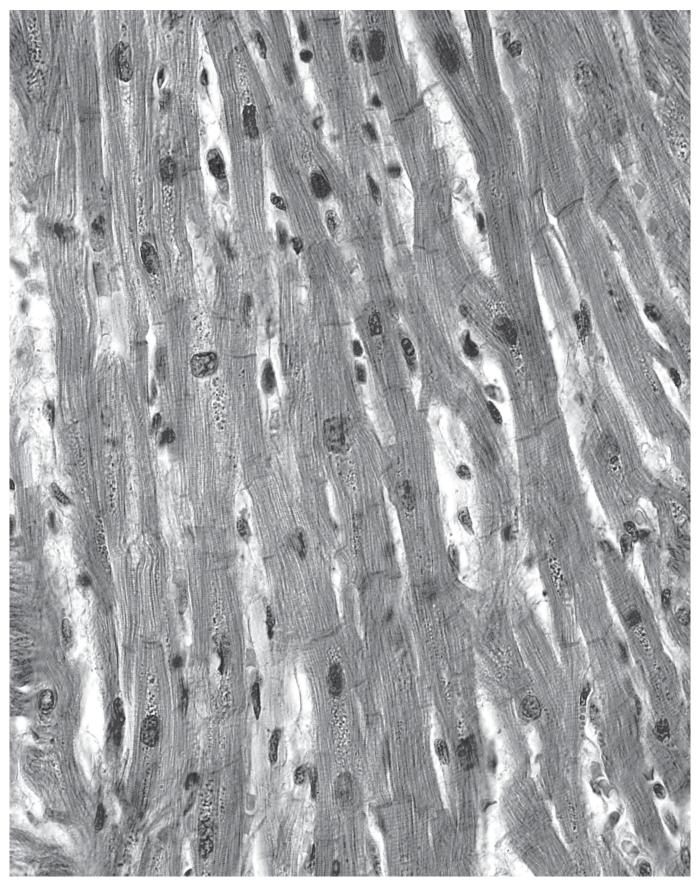

Blueringmedia/Shutterstock

HUMAN STEM CELL APPLICATIONS

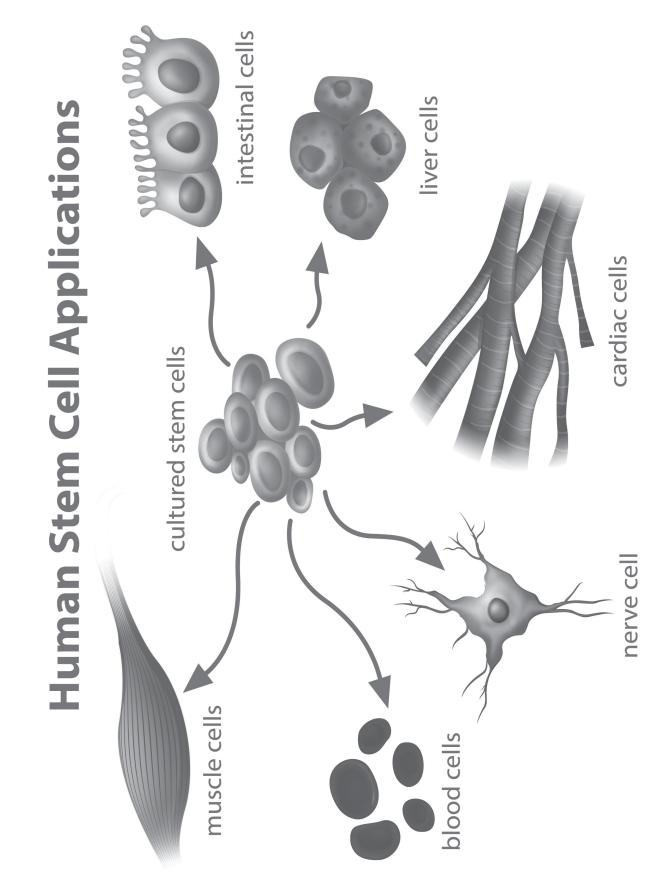

Blamb/Shutterstock

HUMAN DIGESTIVE SYSTEM

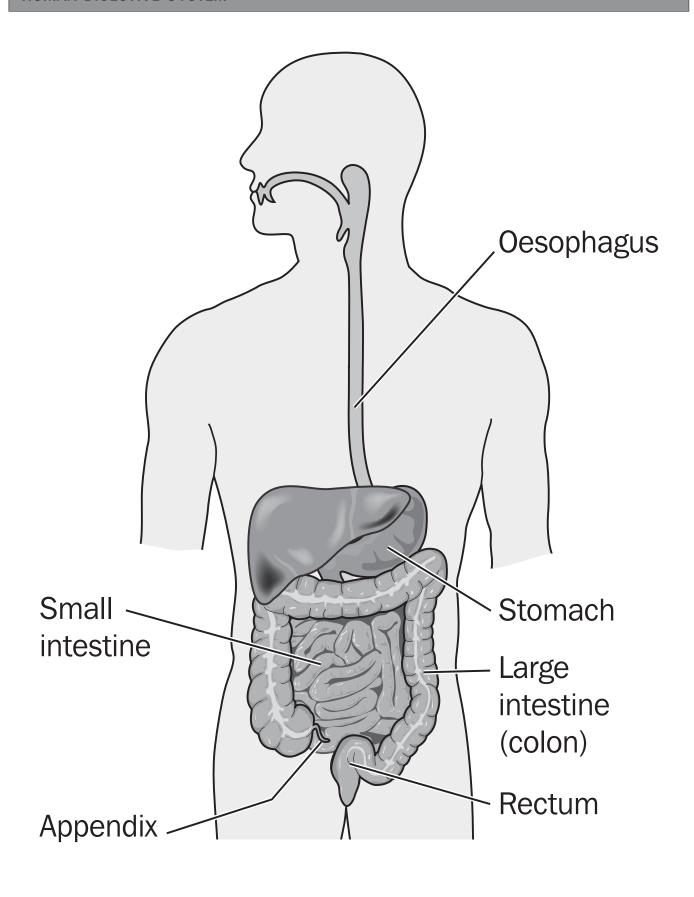

HUMAN CIRCULATORY SYSTEM

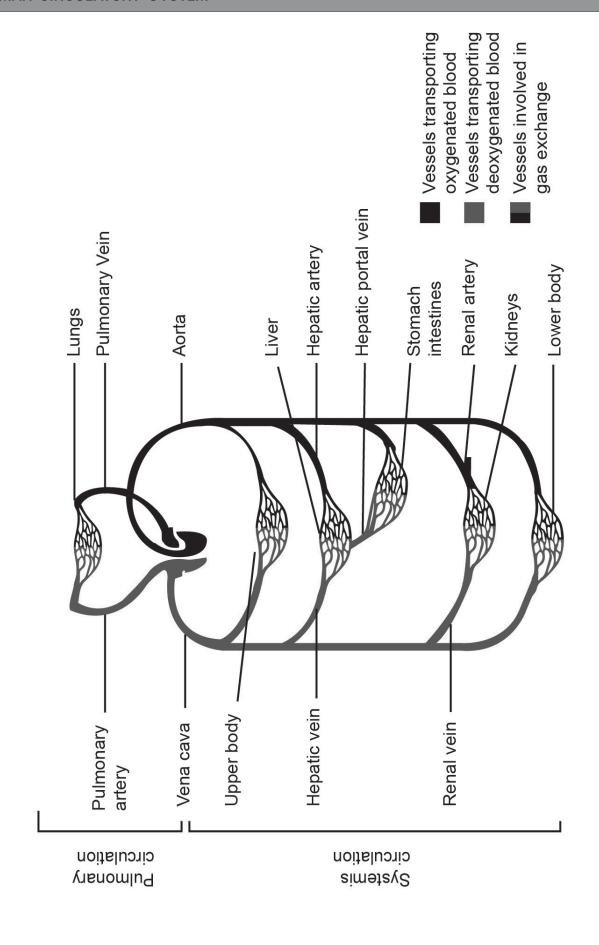

Magic Mine/Shutterstock

HUMAN LUNGS AND TRACHEA

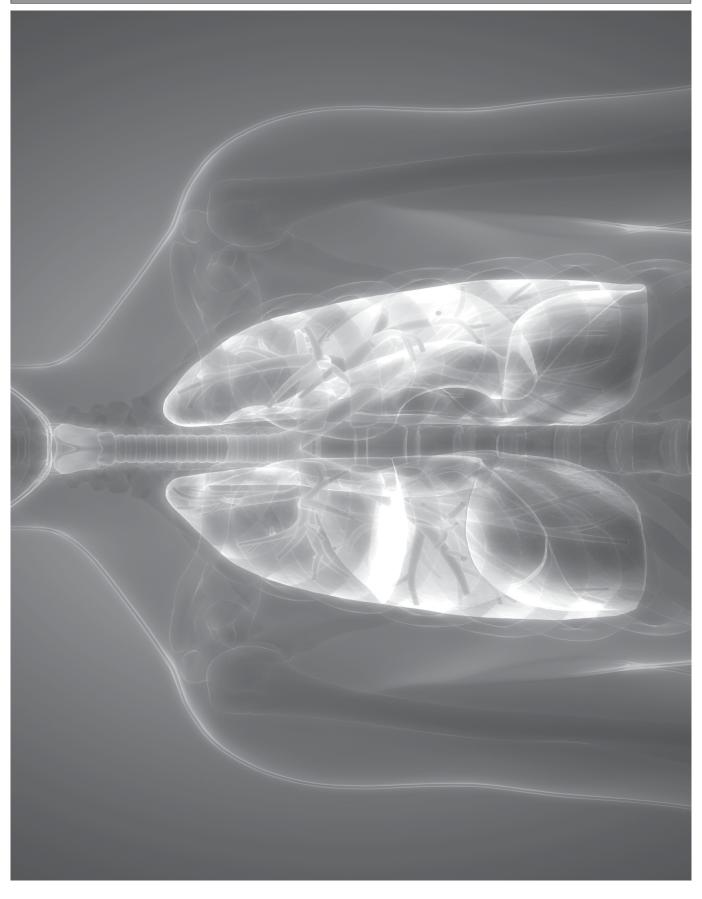

RESOURCE 10.1

Mr3d/Shutterstock

HUMAN SKELETON

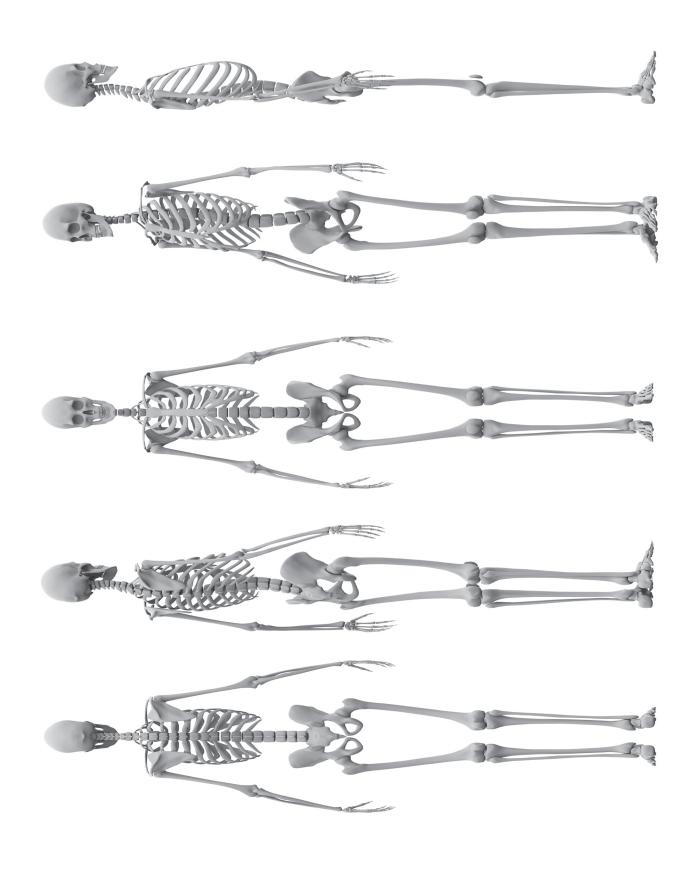

RESOURCE 10.2

Stihil/Shutterstock

HUMAN ARM FLEXING THE BICEP

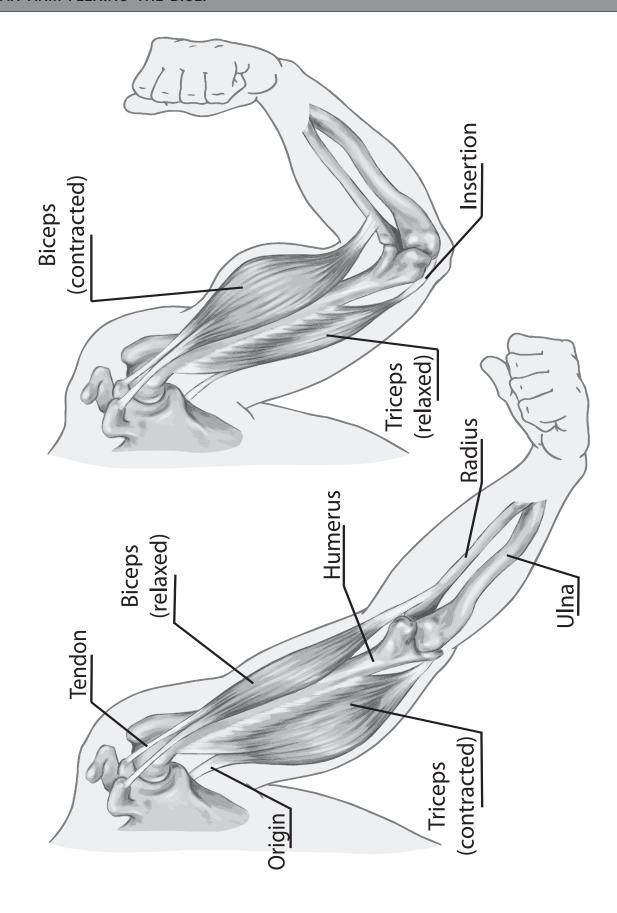

Neokruger/Shutterstock

ORGANS OF THE HUMAN EXCRETORY SYSTEM

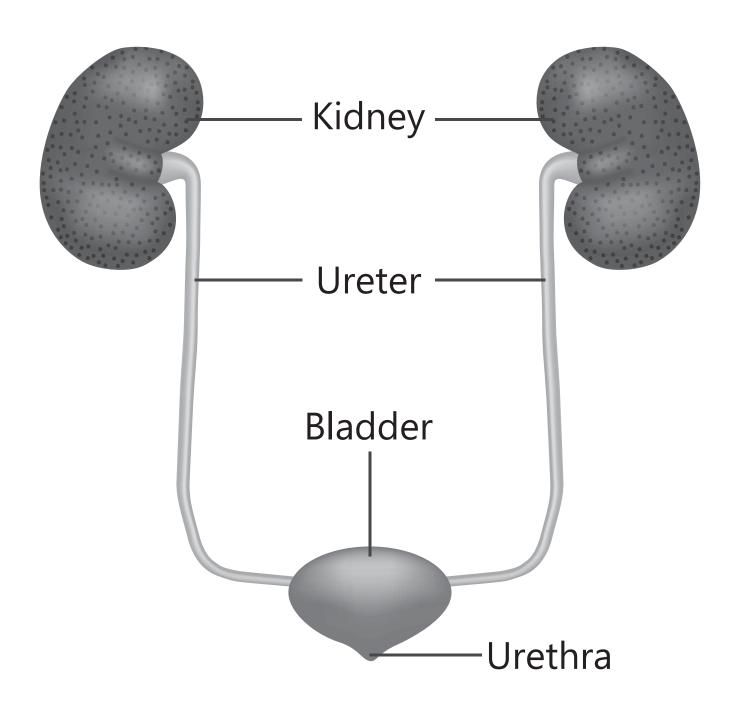

HUMAN NERVOUS SYSTEM

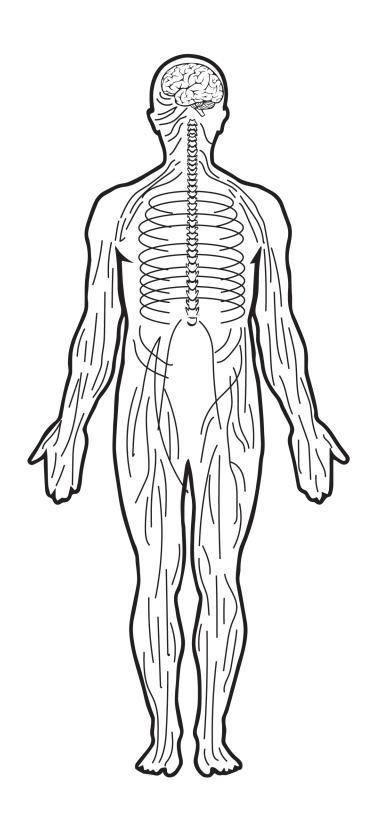

Pretty Vectos/Shutterstock

POSITION OF MALE AND FEMALE REPRODUCTIVE ORGANS IN THE BODY

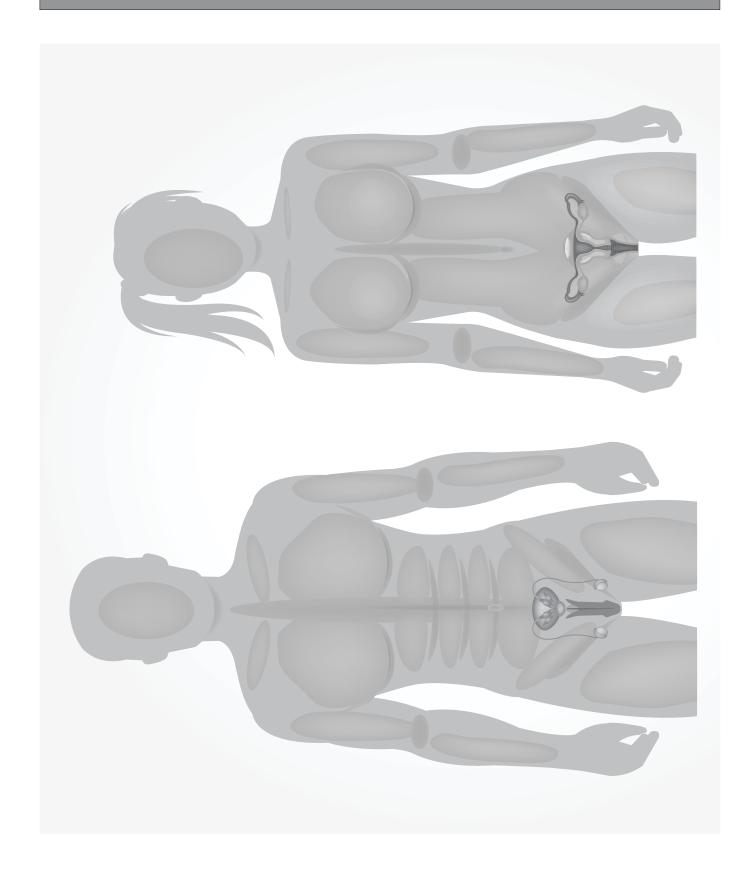

Moremar/Shutterstock

HEIGHT CHANGES IN GIRLS AND BOYS



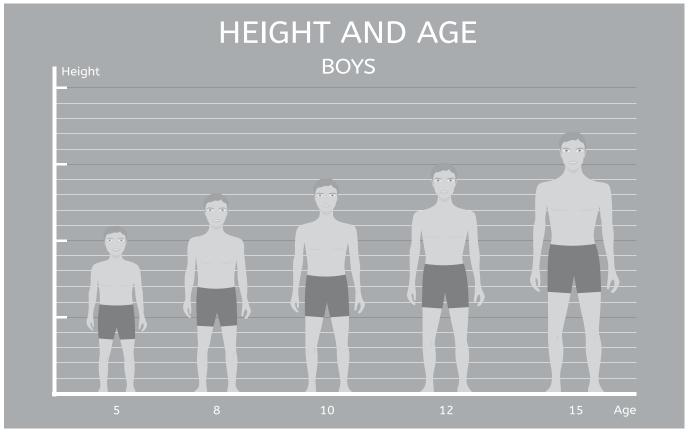

Alila Medical Media/Shutterstock

LOCATION OF THE PITUITARY GLAND

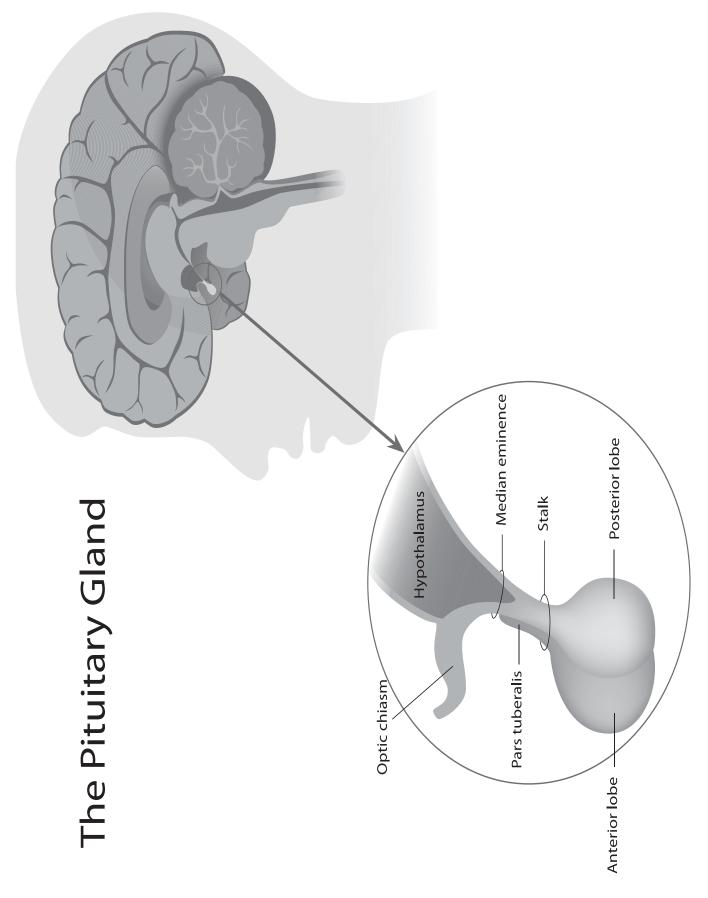

RESOURCE 16.1

Ducu59us/Shutterstock

FEMALE REPRODUCTIVE SYSTEM

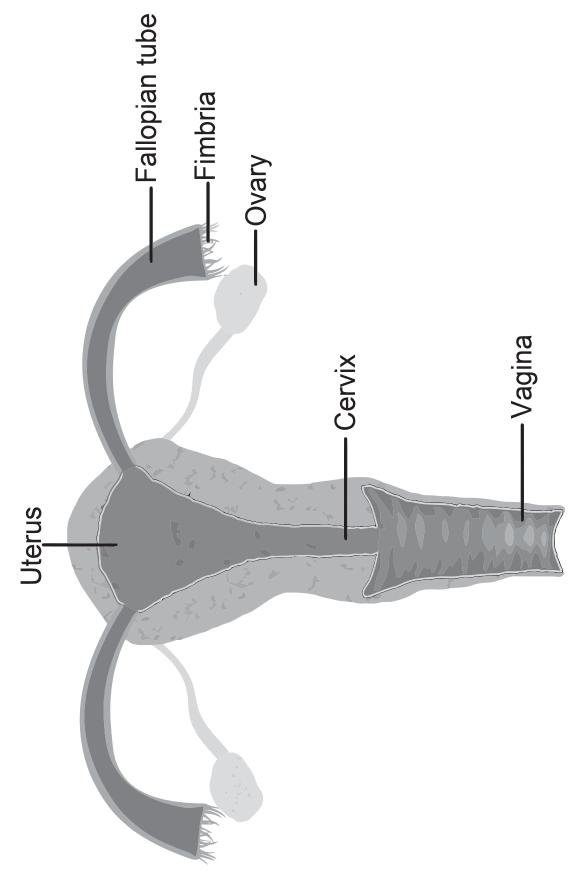

RESOURCE 16.2

BlueRingMedia/Shutterstock

MALE REPRODUCTIVE SYSTEM

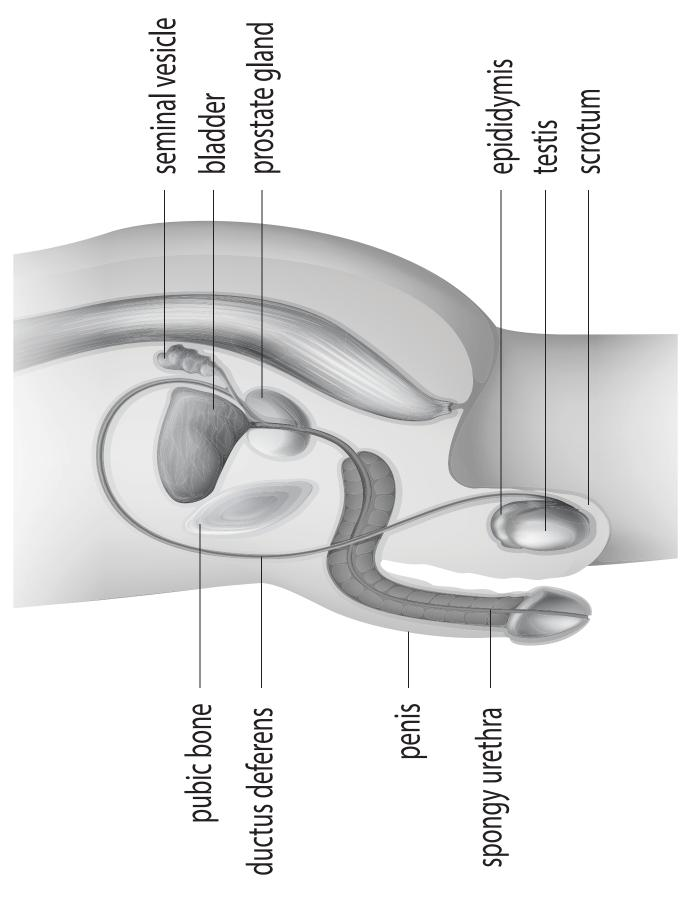

Crystal Eye Studio/Shutterstock

CHANGES IN THE UTERUS DURING THE MENSTRUAL CYCLE

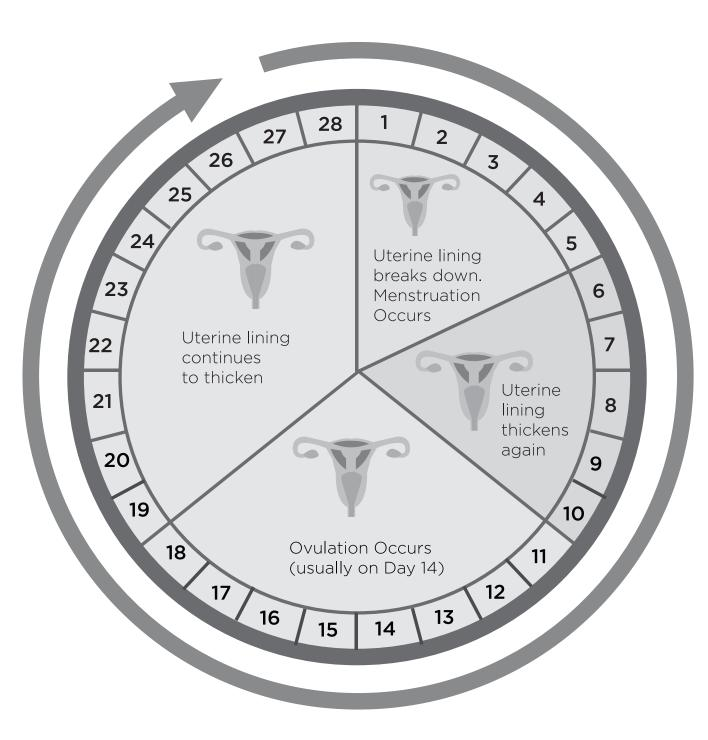

Picture Store/Shutterstock

EXAMPLES OF DIFFERENT CONTRACEPTION METHODS



Psczczola/Shutterstock

PROCESSES OF THE RESPIRATORY SYSTEM

RESPIRATORY SYSTEM

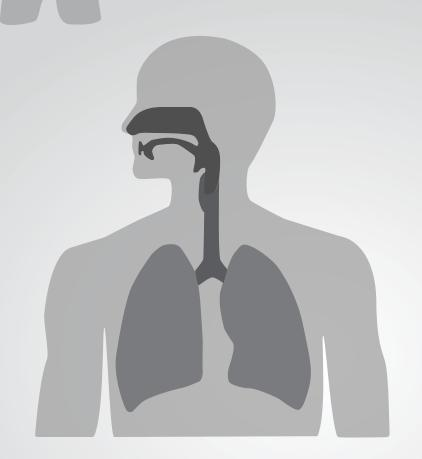

diagram of the respiratory system

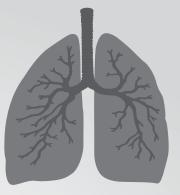

lungs

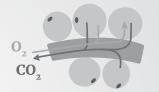

gas exchange inside

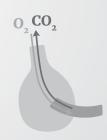

external gas exchange

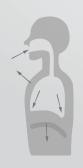

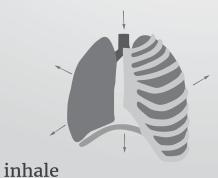



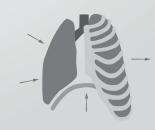

exhale

L. Cosmo/Shutterstock

HUMAN RESPIRATORY SYSTEM

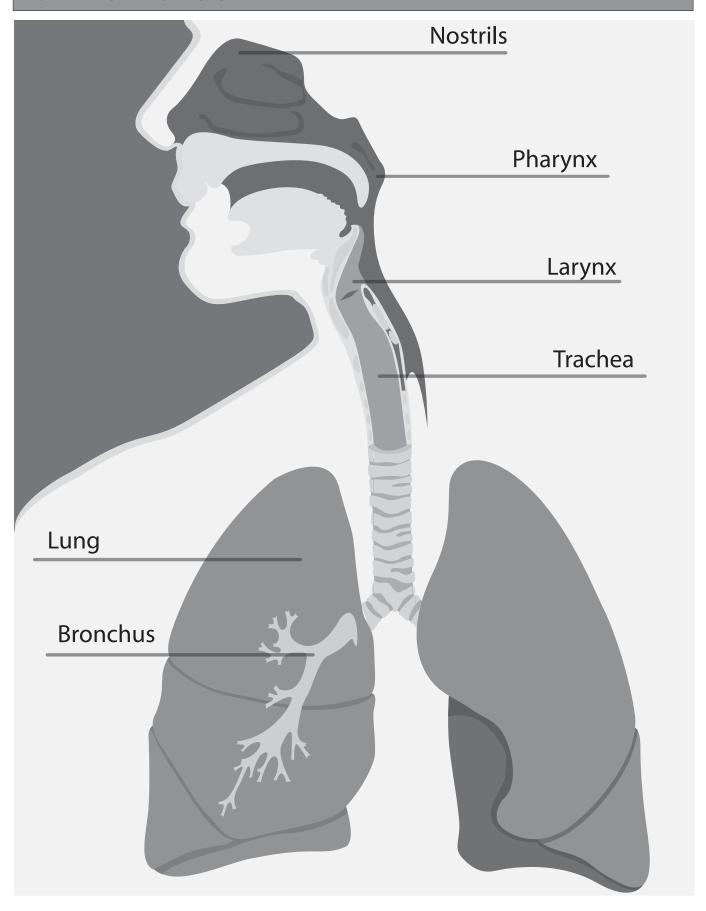

Ezume Images/Shutterstock

BLOOD VESSELS FOUND IN MALE HANDS



Designua/Shutterstock

DIAGRAM OF THE MITOCHONDRION

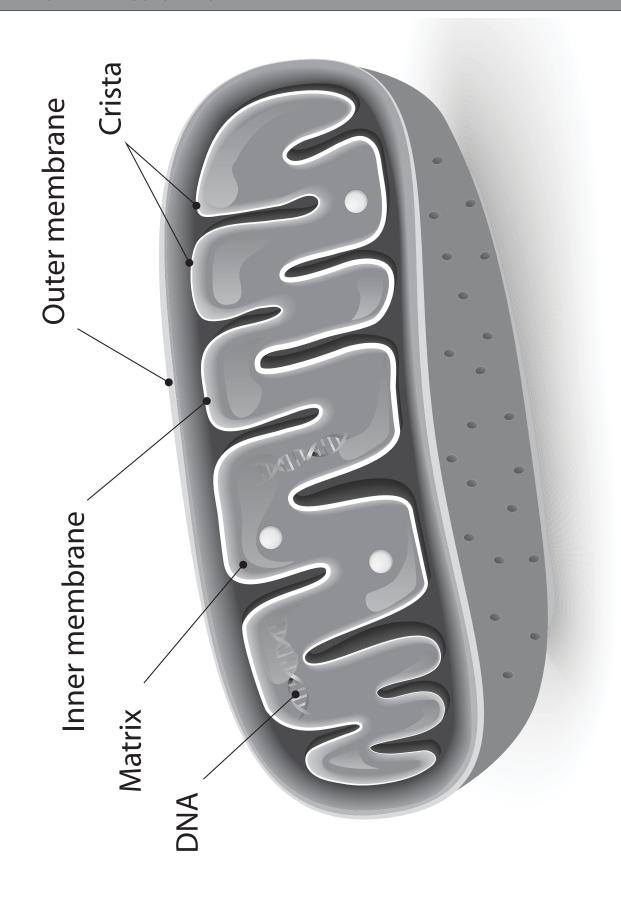

Jackinnboaz/Shutterstock

MOVEMENT OF THE DIAPHRAGM DURING INHALATION AND EXHALATION

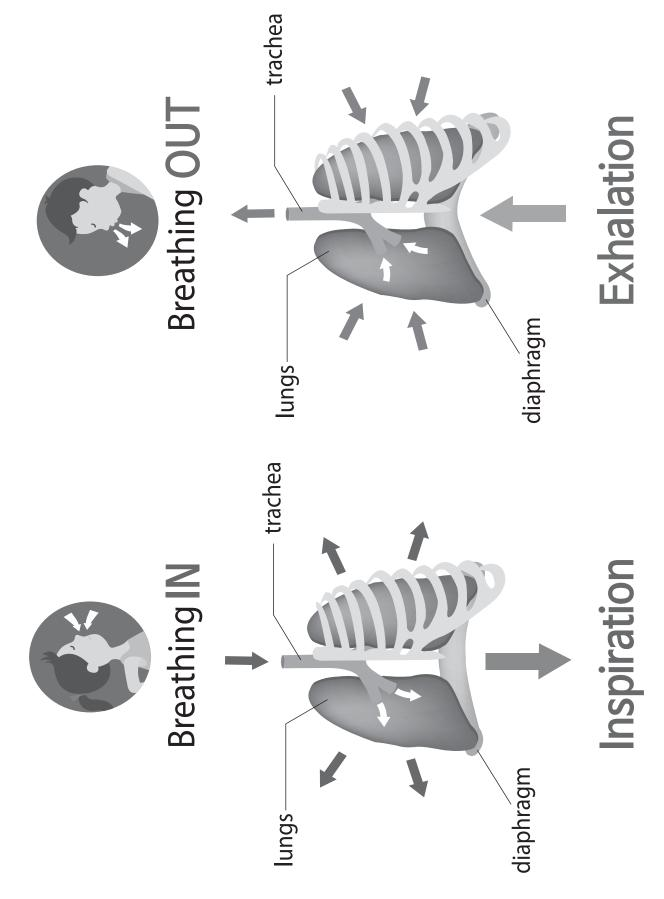

Elenabsl/Shutterstock

A HEALTHY MEAL

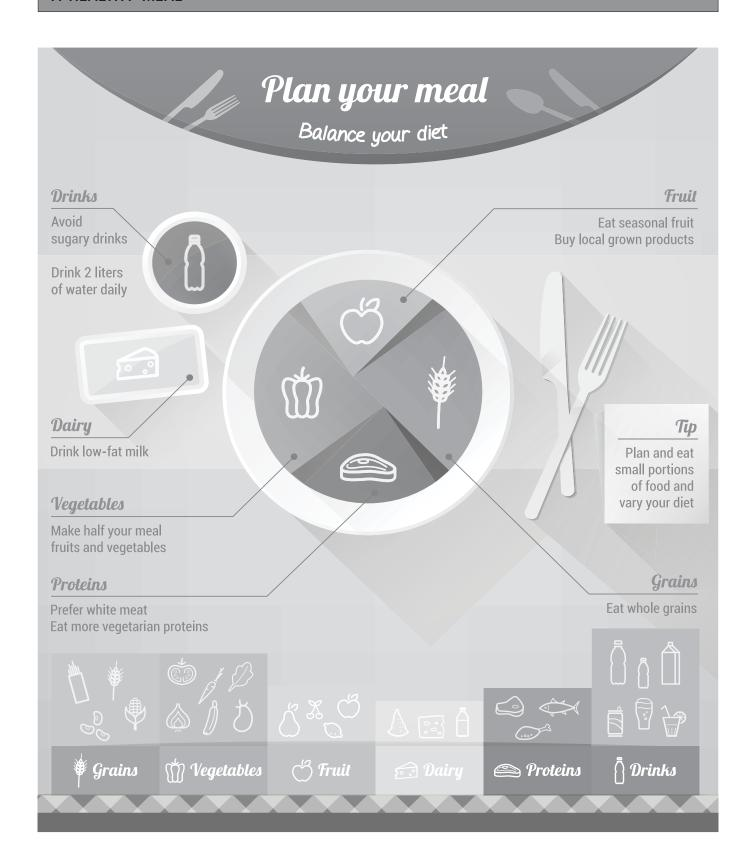

R. Mackenzie/Shutterstock

FOOD THAT CONTAINS STARCH



C. Georghious/Shutterstock

ORGANS OF THE DIGESTIVE SYSTEM

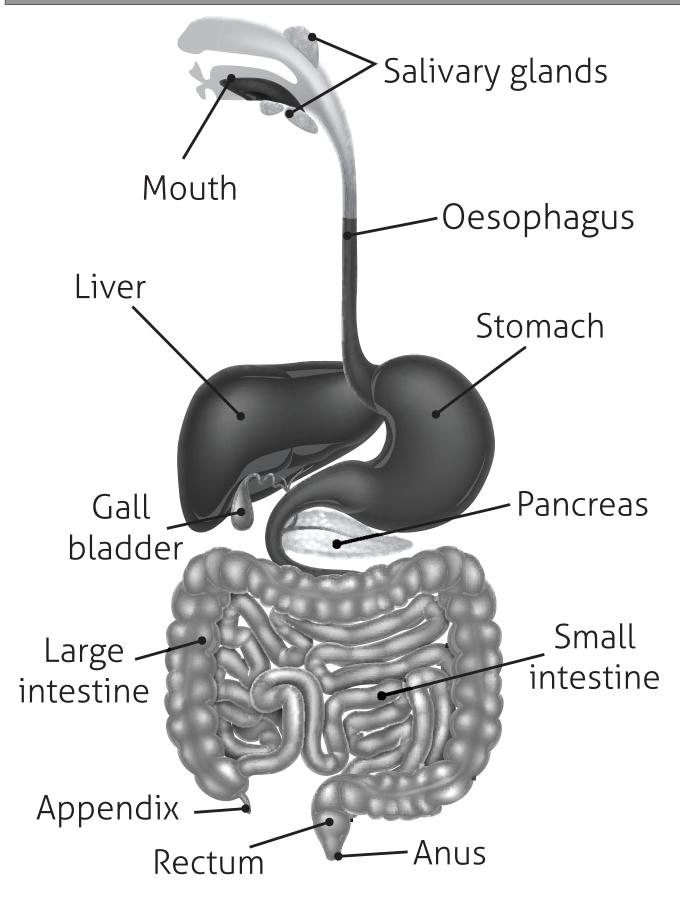

RESOURCE 27 Designua/Shutterstock THE HUMAN MOUTH Canine Molars Lateral incisor Oropharynx **Premolars** Central incisor Labial frenulum Hard palate Soft palate

Tonsils

Gnm